

SCARBAN Case:

Hypertrophic scar following burns

1. Case description

Patient age	16 years
Gender	Male
Cause	July 27, 2020: Burns to the right side of the chest, axilla and arm following the explosion of a bottle of methylated spirits during a barbecue.
Reason for scar treatment	Aftercare of hypertrophic scars following burns.
Start of scar treatment	September 25, 2020
Therapy	- Scarban Elastic. - Long-sleeved pressure garment on the right side, combined with a pressure glove, and a short sleeve on the left side. - Physiotherapy and moisturising treatment.

2. Evolution of the scar



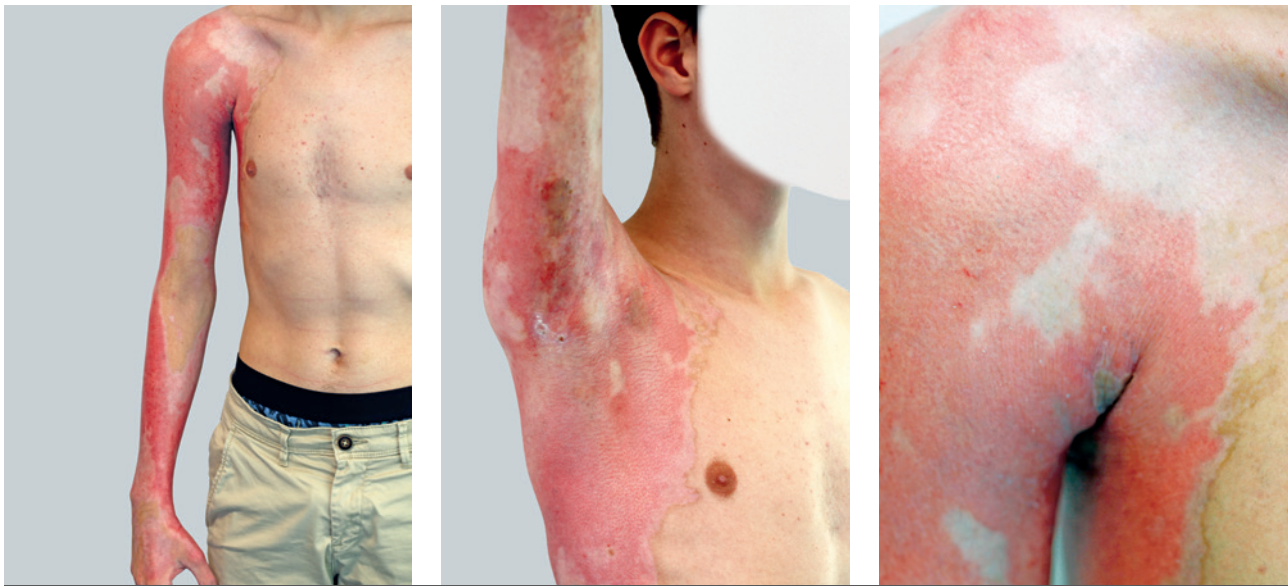

September 10, 2020 - Prior to the use of Scarban Elastic



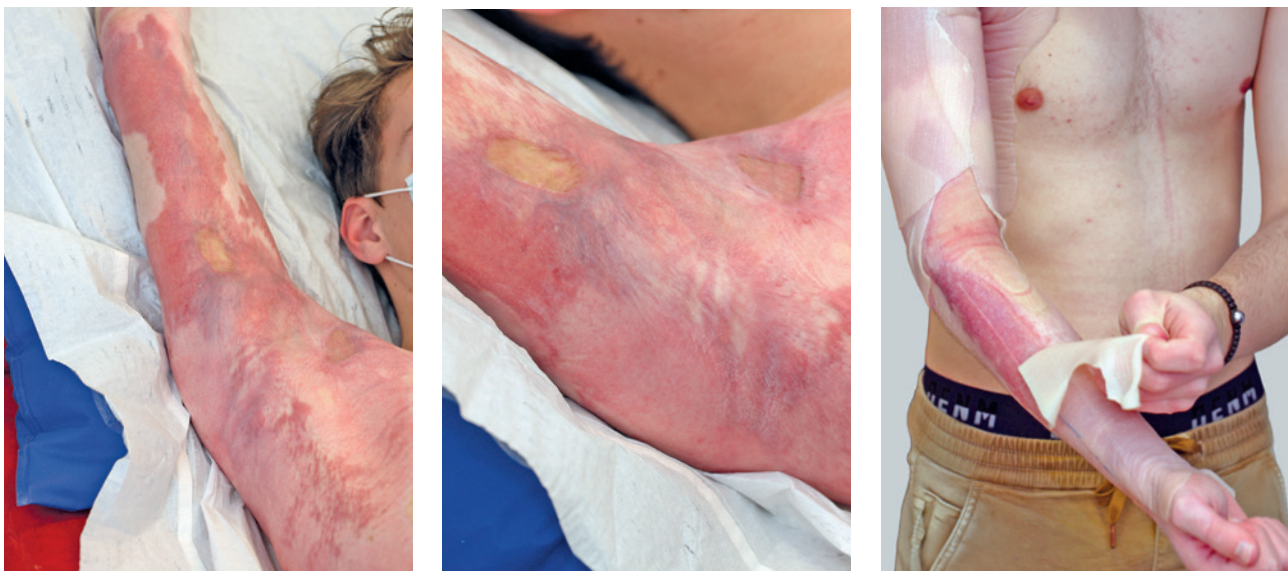

December 10, 2020 - 2 months after starting the use of Scarban Elastic



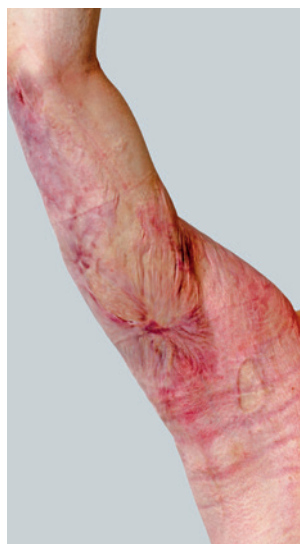

January 27, 2022



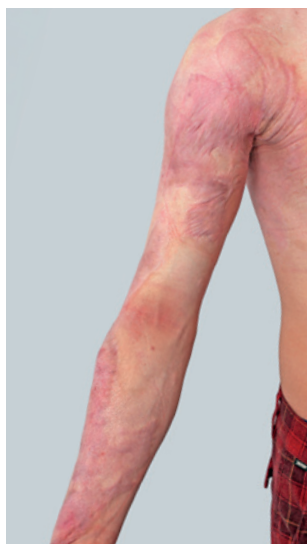

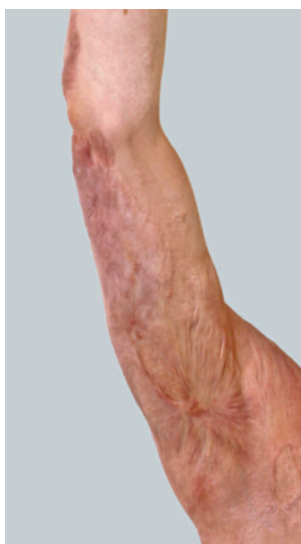

April 28, 2022 – End of treatment



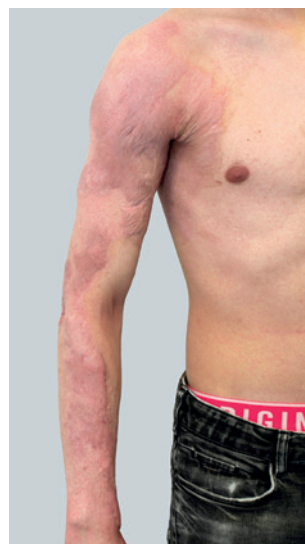

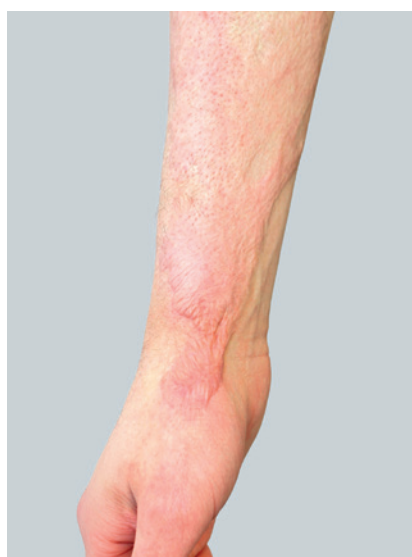

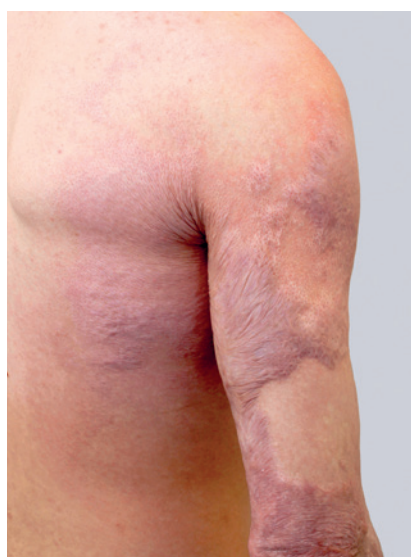

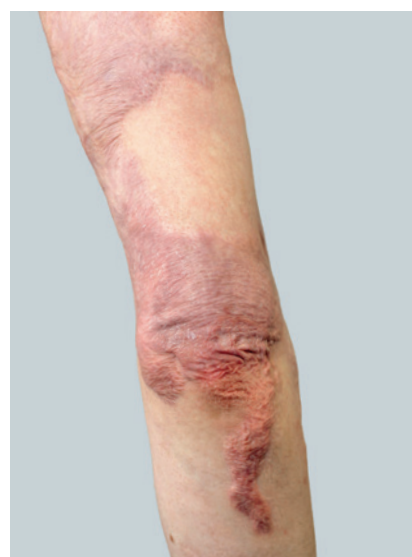

April 28, 2022 – End of treatment

3. Conclusions by medical team

- In January 2022, the patient showed good progress. At the time, there was still some cosmetic concern regarding the scar on the wrist, but there were no functional limitations affecting the right wrist, the elbow and the shoulder. The scars also became lighter in colour.
- Physiotherapy could gradually be reduced.
- By the end of April 2022, the patient had achieved a good treatment outcome, and treatment could therefore be discontinued.
- The erythema is expected to continue fading over time. If desired by the patient, the appearance of the scars can be further improved in the future by means of dermatography (medical tattooing).
- Continued UV protection and skin hydration will be maintained.

4. Patient's experience

- The patient is pleased that he has regained normal use of his wrist, elbow and shoulder.
- He is satisfied with the overall treatment outcome.

Authors: Mr. C. Colla, Certified Prosthetist-Orthotist (CPO), Maastricht University Medical Centre (UMC), Department of Plastic Surgery, The Netherlands. Prof. Dr E. van den Kerckhove, Professor of Physiotherapy, specialising in Hand and Burn Rehabilitation, Maastricht University Medical Centre (UMC), Department of Plastic Surgery, The Netherlands.