# Case ALHYDRAN: Radiotherapy

#### 1. Case study description

| patient age        | 42 years                                       |
|--------------------|--|
| gender             | female   |
| diagnosis          | breast carcinoma                               |
| therapy after care | ALHYDRAN during and after the radiation period |

## 2. Evolution of the skin

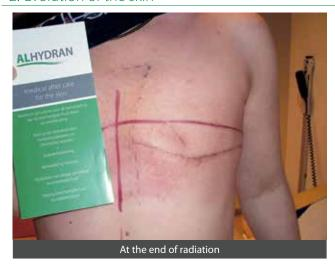

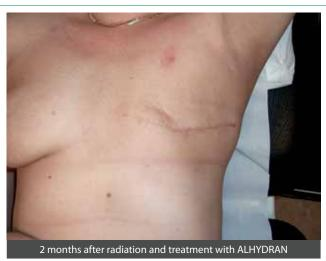

## 3. Conclusions medical team

- ALHYDRAN is a good alternative for cetomacrogol
- Patients are almost always positive about its use
- ALHYDRAN is better than an Aloe Vera gel only, due to hydrating properties of ALHYDRAN If only a gel is used, the radiated skin will become too dry and flaky
- ALHYDRAN is used with grade I and II radiation dermatitis

#### 4. Patient experience

- ALHYDRAN is better than an indifferent cream (cetomacrogol), because ALHYDRAN eliminates the pain of radiation skin burn
- ALHYDRAN reduces itching
- ALHYDRAN was easy to apply and has a neutral odour